

**DOUBLE**

**S U R G I C A L**  
**J E O P A R D Y**

**4.0**

**IMPORTANT:**

For this game to work, use only the navigation buttons provided to get from one screen to another.

**RASACS**

**RESIDENT AND ASSOCIATE SOCIETY**



**AMERICAN COLLEGE OF SURGEONS**

*Inspiring Quality:  
Highest Standards, Better Outcomes*

**100+years**

**RASACS**  
RESIDENT AND ASSOCIATE SOCIETY

DOUBLE  
SURGICAL  
JEOPARDY  
4.0

200 Points

Traditional size cutoff for  
indication for repair of AAA  
in men

**RASACS**  
RESIDENT AND ASSOCIATE SOCIETY



200 Points

What is 5 cm?

**RASACS**  
RESIDENT AND ASSOCIATE SOCIETY



400 Points

This post-arteriovenous fistula syndrome is characterized by pallor and diminished pulses in the ipsilateral hand which improve with compression of the fistula

400 Points

# What is steal syndrome?

**RASACS**  
RESIDENT AND ASSOCIATE SOCIETY



600 Points

Also the name of a common construction tool, this surgical procedure is used for the treatment of AV fistula steal syndrome

600 Points

# What is a DRIL procedure?

**RASACS**  
RESIDENT AND ASSOCIATE SOCIETY





800 Points

This lower extremity venous outflow obstruction is caused most commonly by compression of the left iliac vein by the right iliac artery

**RASACS**  
RESIDENT AND ASSOCIATE SOCIETY



800 Points

# What is May-Thurner syndrome?

**RASACS**  
RESIDENT AND ASSOCIATE SOCIETY



1000 Points

This eponymous sign occurs in thoracic outlet syndrome, with loss of the radial pulse with rotation of the head to the ipsilateral side and extension of the neck

1000 Points

# What is Adson's sign?

**RASACS**  
RESIDENT AND ASSOCIATE SOCIETY



200 Points

There is no somatic pain  
above this junction between  
the embryonic hindgut and the  
embryonic proctodeum

200 Points

# What is the dentate line?

**RASACS**  
RESIDENT AND ASSOCIATE SOCIETY





400 Points

This is a full-thickness resection to address rectal prolapse in an elderly woman with comorbidities that preclude an abdominal operation

400 Points

What is perineal  
rectosigmoidectomy (Altemeier  
or Delorme procedure)?

**RASACS**  
RESIDENT AND ASSOCIATE SOCIETY





600 Points

This is the standard treatment  
for squamous cell carcinoma of  
the anal canal

**RASACS**  
RESIDENT AND ASSOCIATE SOCIETY



600 Points

What is chemoradiation (also accept Nigro protocol)?

**RASACS**  
RESIDENT AND ASSOCIATE SOCIETY



800 Points

This rule helps anticipate the expected internal opening of a perianal fistula based upon the location of its external opening

800 Points

# What is Goodsall's rule?

**RASACS**  
RESIDENT AND ASSOCIATE SOCIETY



1000 Points

This is the eponym for  
intraepidermal adenocarcinoma  
of the anus

**RASACS**  
RESIDENT AND ASSOCIATE SOCIETY



1000 Points

# What is Paget's disease?

**RASACS**  
RESIDENT AND ASSOCIATE SOCIETY





200 Points

This international criteria is used to determine candidacy for liver transplantation in the setting of HCC

200 Points

# What is Milan?

**RASACS**  
RESIDENT AND ASSOCIATE SOCIETY





400 Points

This classification system is used to assign the likelihood of malignancy following a thyroid fine needle aspiration biopsy

400 Points

# What is Bethesda?

**RASACS**  
RESIDENT AND ASSOCIATE SOCIETY





600 Points

This set of diagnostic criteria is used to screen individuals for a family history of heritable colon cancer involving mismatch repair genes

600 Points

# What is Amsterdam?

**RASACS**  
RESIDENT AND ASSOCIATE SOCIETY





800 Points

This criteria is used to diagnose patients with acute respiratory distress syndrome

800 Points

# What is Berlin?

**RASACS**  
RESIDENT AND ASSOCIATE SOCIETY





1000 Points

This international consensus guideline is used to classify intraductal pancreatic mucinous neoplasms

1000 Points

# What is Fukuoka?

**RASACS**  
RESIDENT AND ASSOCIATE SOCIETY







200 Points

Isolated lower extremity crush injury places this organ system at risk of failure

**RASACS**  
RESIDENT AND ASSOCIATE SOCIETY





200 Points

# What are the kidneys (renal)?

**RASACS**  
RESIDENT AND ASSOCIATE SOCIETY



400 Points

This splenic grade laceration  
involves the hilum

**RASACS**  
RESIDENT AND ASSOCIATE SOCIETY



400 Points

# What is a grade 4?

**RASACS**  
RESIDENT AND ASSOCIATE SOCIETY





# DAILY DOUBLE

**RASACS**  
RESIDENT AND ASSOCIATE SOCIETY



This scoring system used to assess viability of injured limbs is a quick and dirty assessment tool



DAILY DOUBLE

# What is the Mangled Extremity Severity Score?

**RASACS**  
RESIDENT AND ASSOCIATE SOCIETY



800 Points

This French surgeon is perhaps best known for his classification of injuries involving the maxilla

**RASACS**  
RESIDENT AND ASSOCIATE SOCIETY





800 Points

# Who is Le Fort?

**RASACS**  
RESIDENT AND ASSOCIATE SOCIETY





1000 Points

The asymptomatic, usually incidental radiographic finding, in which a part of the intestine is located between the liver and the diaphragm

1000 Points

# What is Chilaiditi's sign?

**RASACS**  
RESIDENT AND ASSOCIATE SOCIETY



200 Points

This surgeon performed the first  
successful liver transplant in  
humans in 1967

**RASACS**  
RESIDENT AND ASSOCIATE SOCIETY





200 Points

# Who is Thomas Starzl?

**RASACS**  
RESIDENT AND ASSOCIATE SOCIETY



400 Points

These four components make up the MELD-Na score used to list patients in order of priority for liver transplantation

400 Points

What is bilirubin, INR, sodium,  
and creatinine?

**RASACS**  
RESIDENT AND ASSOCIATE SOCIETY



600 Points

This is the largest size a hepatocellular carcinoma can be to still qualify for liver transplantation under Milan criteria



600 Points

What is 5 cm?

**RASACS**  
RESIDENT AND ASSOCIATE SOCIETY



800 Points

This imaging study should be emergently performed on an acutely anuric fresh kidney transplant patient

**RASACS**  
RESIDENT AND ASSOCIATE SOCIETY



800 Points

What is renal Doppler  
ultrasound?  
(must specify Doppler)

**RASACS**  
RESIDENT AND ASSOCIATE SOCIETY



1000 Points

Due to this portion of the graft's susceptibility to hypoxia, this complication occurs more frequently in patients undergoing liver transplantation using a donation after circulatory death organ

1000 Points

# What is biliary stenosis?

**RASACS**  
RESIDENT AND ASSOCIATE SOCIETY



200 Points

This diaper finding is associated with intussusception in pediatric populations

**RASACS**  
RESIDENT AND ASSOCIATE SOCIETY





200 Points

What is a currant jelly stool?

**RASACS**  
RESIDENT AND ASSOCIATE SOCIETY



400 Points

This radiographic finding is associated with colonic volvulus

**RASACS**  
RESIDENT AND ASSOCIATE SOCIETY







400 Points

What is a coffee bean or kidney  
bean sign?

**RASACS**  
RESIDENT AND ASSOCIATE SOCIETY





600 Points

This radiographic finding of a short sharp narrowing of the colon is often a harbinger of malignancy

600 Points

# What is an apple core lesion?

**RASACS**  
RESIDENT AND ASSOCIATE SOCIETY





800 Points

This macular finding is often associated with metabolic storage diseases such as  
**Tay-Sachs**

800 Points

What is a cherry red spot?

**RASACS**  
RESIDENT AND ASSOCIATE SOCIETY



# DAILY DOUBLE

**RASACS**  
RESIDENT AND ASSOCIATE SOCIETY



DAILY DOUBLE

This erythematous and bumping  
oral cavity finding has been  
seen in scarlet fever and  
Kawasaki disease

**RASACS**  
RESIDENT AND ASSOCIATE SOCIETY





DAILY DOUBLE

# What is a strawberry tongue?

**RASACS**  
RESIDENT AND ASSOCIATE SOCIETY







# FINAL SURGICAL JEOPARDY

**RASACS**  
RESIDENT AND ASSOCIATE SOCIETY



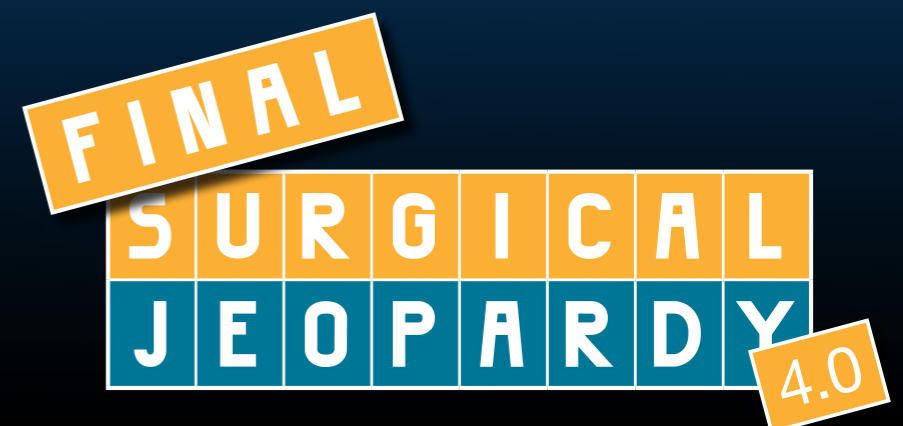

**RASACS**  
RESIDENT AND ASSOCIATE SOCIETY

**FINAL**  
**SURGICAL**  
**JEOPARDY**  
**4.0**

Derived from the French word for rodent or “gnawer,” this surgical instrument is often used in orthopaedic operations to clean off bone fragments

# What is a rongeur?

**RASACS**  
RESIDENT AND ASSOCIATE SOCIETY



# RASACS

RESIDENT AND ASSOCIATE SOCIETY

S U R G I C A L  
J E O P A R D Y

4.0



100+years

AMERICAN COLLEGE OF SURGEONS

*Inspiring Quality:  
Highest Standards, Better Outcomes*